Clinical Case Reports International



An Accidental Intracapsular Extraction

Basma Mrini, Lina Boualila* and Lalla Ouafae Cherkaoui

Department of Ophthalmology, Ibn Sina University Hospital, Morocco

Clinical Image

A 24 year old man, without any medical history, was the victim of a globe injury of the right eye by a fall on a door handle (Figure 1).

The ophthalmologic examination revealed in the traumatized eye, a negative luminous perception, a diffuse subconjunctival hemorrhage, a paralimbic corneal wound ranging from 12 h to 4 h in the manner of a keratotomy, a nasal scleral wound, an externalization of the lens and a hyphema stage 4. The fundus was inaccessible. We washed the anterior chamber and sutured the two wounds.

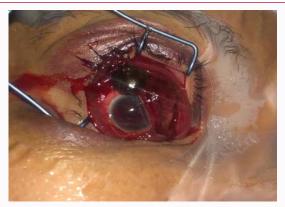

Figure 1: Injuried eye.

OPEN ACCESS

*Correspondence:

Lina Boualila, Department of Ophthalmology, Ibn Sina University Hospital, Rabat, Morocco, E-mail: I.boualila @um5s.net.ma Received Date: 24 Feb 2022 Accepted Date: 08 Mar 2022 Published Date: 15 Mar 2022

Citation:

Mrini B, Boualila L, Cherkaoui LO. An Accidental Intracapsular Extraction. Clin Case Rep Int. 2022; 6: 1300.

Copyright © 2022 Lina Boualila. This is an open access article distributed under the Creative Commons Attribution License, which permits unrestricted use, distribution, and reproduction in any medium, provided the original work is properly cited.